

Carcinoma of Unknown Primary (CUP) in a patient presenting with lower back pain: An Important Clinical Lesson

Jamie Hind*, Gur Aziz Sidhu, Chris Powell, Andrew Lacon, Neil Ashwood

Department of Trauma and Orthopaedic, University Hospital Derby and Burton, Belvedere Road, Burton on Trent, DE13 ORB, UK

Correspondence to: Jamie Hind, Department of Trauma and Orthopaedic, University Hospital Derby and Burton, Belvedere Road, Burton on Trent, DE13 0RB, UK; E-mail: jamie.hind@nhs.net

Received date: September 6, 2020; Accepted date: September 15, 2020; Published date: September 22, 2020

Citation: Hind J, Sidhu GA, Powell C, et al. (2020) Carcinoma of Unknown Primary (CUP) in Female Presenting with Lower Back Pain: An Important Clinical Lesson. Onco Tum Res 1(1): pp. 1-3.

Copyright: ©2020 Hind J, et al. This is an open-access article distributed under the terms of the Creative Commons Attribution License, which permits unrestricted use, distribution and reproduction in any medium, provided the original author and source are credited.

ABSTRACT

Carcinoma of unknown primary (CUP) is associated with high rates of morbidity and mortality. We report a case of a 33-year-old female, diagnosed with CUP, after presenting with gradual onset worsening lower back pain. Immunohistochemistry, blood tests, further investigations, and Multidisciplinary team meetings failed to identify the primary malignancy. This is not an uncommon pathway for patients with CUP. This report highlights how CUP can affect the quality of life of patients and how management for CUP should be focused on enhancing Quality of Life (QOL). It also addresses the difficulty of identifying which group of patients may benefit from further investigations to identify the primary and thus receive target treatment therapy.

Keywords:

Carcinoma, Tumour, Computerised tomography.

Introduction

Malignancy of Unknown Origin (MUO) or Carcinoma of Unknown Primary (CUP), is a rare condition, however, it remains a serious public health concern[1,2]. It represents the fourth most common cause of death from cancer [3]. The malignancies often possess a unique set of biochemical and genetic mechanisms which result in an aggressive phenotype that does not respond well to chemotherapy [1,2,4-6]. The one-year survival for patients with CUP is currently less than 2% [1,2]. Spinal metastasis can be associated with CUP and can result in a particularly poor quality of life with back pain, pathological factures, vertebral instability, and cord compression [4,7]. Cord compression can be a pre-terminal event [7]. Some of the challenges faced with CUP is the early diagnosis and symptomatic control.

Case Presentation

A 33-year-old female presented to the Emergency Department with a three-month history of worsening back pain and reduced mobility. There was no history of trauma and no reported neurology. She also explained that she had a reduced appetite and had lost 7kg in weight. The patient had a past medical history of spontaneous pneumothorax and breast fibroadenoma which was surgically removed. She had a family history of breast cancer. She was not on any regular medication. A plain thoracolumbar radiograph was performed which demonstrated vertebral collapse at L1 and L2 with pedicle destruction (Figure 1).

A subsequent MRI spine was performed which demonstrated cauda equina compression at L2 with diffuse signal abnormalities in the T12-S1 vertebral bodies suggestive of widespread metastatic disease (Figure 2). A Computerised Tomography (CT) scan of the chest, abdomen, and pelvis was performed which identified a large irregular, lobulated, retroperitoneal mass straddling the midline at the level of the adrenal glands,

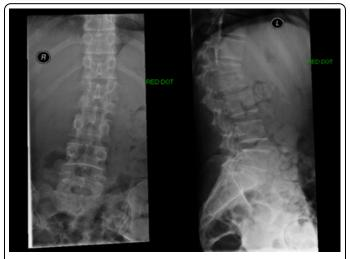

Figure 1: Plain AP and Lateral radiographs of Lumbar Spine demonstrating the collapse of the vertebral bodies of L1 and L2 with the destruction of the pedicles.

with no clear origin (Figure 3). Tumour markers (CEA, CA19-9, CA-125, alpha-fetoprotein, hCG) were all negative. The patient underwent urgent surgical spinal decompression, stabilization, and biopsy (Figure 3).

Histology from the L2 vertebral body confirmed metastatic adenocarcinoma. Initial Immunohistochemistry (IHC) indicated thyroid carcinoma (positive for Cytokeratin 7, Cytokeratin 19, and Thyroglobulin) but was inconclusive. Recognizing the limitations of IHC, the Head and Neck Multidisciplinary Team (MDT) recommended further IHC panels in this patient which subsequently excluded thyroid cancer (negative for S100 and Thyroglobulin) and suggested renal cell carcinoma. A wholebody nuclear medicine bone scan showed extensive skeletal spread including vertebral hot spots and asymptomatic metastases in the occipital skull and left hemipelvis. The working diagnosis of renal cell carcinoma in this patient was not confirmed. Deterioration in the patient's condition made tissue diagnosis of the retroperitoneal mass inappropriate. Mammography was considered but due to normal breast Citation: Hind J, Sidhu GA, Powell C, et al. (2020) Carcinoma of Unknown Primary (CUP) in Female Presenting with Lower Back Pain: An Important Clinical Lesson. Onco Tum Res 1(1): pp. 1-3.

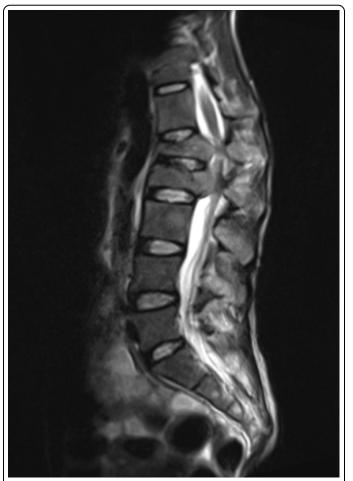

Figure 2: T2-weighted MRI demonstrates collapse fractures of L1 and L2 vertebrae with diffuse signal abnormality throughout the body and extending into the pedicles. There is also marked bulging of the posterior cortices of these vertebrae into the spinal canal.

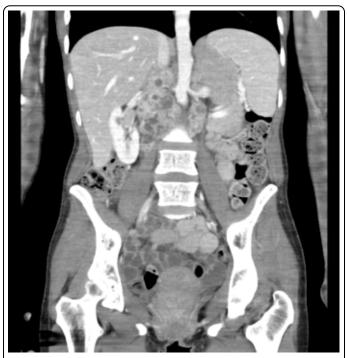

Figure 3: CT of the Thorax, Abdomen, and Pelvis with contrast. Demonstrating a large, irregular, lobulated retroperitoneal mass lesion containing multiple, well defined, cystic areas in the upper abdomen straddling the midline.

examination and CT findings, this was also deemed unnecessary. The presence of strong family history for inherited breast cancer in this patient may have indicated further evaluation for BRCA1 and BRCA 2 tumour suppressor gene mutations. Following the spinal decompression, her condition continued to decline, and her mobility remained poor. Physiotherapy and palliative radiotherapy were planned but deferred due to her rapid deterioration. She was discharged home with a full package of care and passed away shortly afterward.

Discussion

Managing patients with CUP is difficult for several different reasons. One reason this condition is so difficult to manage is because the unknown origin and nature of the cancer. For this reason, the patient is often managed by the team that the patient was initially referred to following the presenting symptom which perhaps may not be the optimal team to be managing the condition. The management of these patients is further complicated by the different investigations that are usually requested for such patients to distinguish a primary cause. This involves separate discussions with other specialists, which often is discussed in their subsequent MDT meetings.

Unfortunately, as a result, the patient may be subjected to delays in involving the palliative care team and addressing their psychosocial needs and concerns. Other cases of CUP document similar challenges including one case of a gentleman who had a retroperitoneal mass of unknown origin that had invaded three adjacent foramen in the lumbar vertebral bodies. His differential diagnosis included tuberculosis and lymphoma. Gastric and pancreatic primaries were suggested based on preliminary CT guided biopsies and IHC. The patient deteriorated and a primary remained unknown [8]. These cases, and others alike, demonstrate that management of CUP is complex. It is not obvious at the first presentation which patients will eventually be diagnosed with CUP. With a low yield, extensive investigation in patients with CUP is criticized [4]. However, the identification of a primary can improve prognosis by allowing targeted treatment and care by site-specific cancer teams [2].

Therefore, some patients will benefit from the extensive investigation. Identifying these patients however is a challenge. Routine use of CT scans has resulted in the diagnosis of up to 20% of cases that would previously have been classified as CUP [2]. Studies suggest that the early use of Positive Emission Tomography-Computed Tomography (PET-CT) in CUP may improve the diagnosis of primary cancer [4,9,10]. However, due to limited evidence, PET-CT is not yet approved in extracervical presentations of MUO [4]. CUP patients will not be diagnosed with a named primary. This is often due to rapid disease progression. Interestingly, 15-25% of post-mortem in patients with CUP also cannot identify a primary [3,5]. With such a prognosis and short timeline between diagnosis and mortality, over investigating this condition can result in longer hospital stays and causes significant psychological and physical distress [4]. The National Health Service (NHS) have recognized these challenges and developed guidelines for managing CUP [4]. The key recommendation of these guidelines is the importance of establishing MUO/CUP teams in hospitals which should streamline the investigation of patients with simultaneous symptom control, treatment, and support [4].

Citation: Hind J, Sidhu GA, Powell C, et al. (2020) Carcinoma of Unknown Primary (CUP) in Female Presenting with Lower Back Pain: An Important Clinical Lesson. Onco Tum Res 1(1): pp. 1-3.

Healthcare professionals need to be aware of these teams to facilitate early referral of MUO/CUP patients. At present, the true incidence of CUP may be underestimated as some deaths are reported as a result of a suspected primary rather than CUP [2,4]. Additionally, increasing the awareness of this condition and enhancing the knowledge of medical professionals that may care for such patients, combined with accurate documentation and prompt communication, can help in developing a more efficient pathway for such patients.

Conclusion

Carcinoma of unknown primary is a serious public health concern with high rates of mortality. Managing these patients is highly complex. Diagnosing this condition is difficult and over investigating may lead to delayed diagnosis and, subsequently, reduced quality of life. This report highlights the importance of early identification and early involvement with the specialist team to optimize patient experience and outcomes.

References

1. Henschke N, Maher CG, Ostelo RWJG, et al. (2013) Red flags to screen for malignancy in patients with low-back pain. Cochrane Database Syst Rev 2013(2): CD008686.

2. Stella M, Senetta R, Cassenti A, et al. (2012) Cancers of unknown primary origin: current perspectives and future therapeutic strategies. J Transl Med 2012(10): pp. 12.

3. Briasoulis E, Pavlidis N (1997) Cancer of Unknown Primary Origin. Oncologist 1997(2): pp.142-152.

4. National Institute for Heath and Clinical Excellence (NICE). Metastatic malignant disease of unknown primary origin Diagnosis and management of metastatic malignant disease of unknown primary origin. Clinical guideline 104 National Collaborating Centre for Cancer and NICE 2010.

5. Van de Wouw AJ, Jansen RL, Speel EJ, et al. (2003) The unknown biology of the unknown primary tumors: a literature review. Ann Oncol 14(2): pp. 191-196.

6. Fizazi K, Greco FA, Pavlidis N, et al (2011) Cancers of unknown primary site: ESMO Clinical Practice Guidelines for diagnosis, treatment and follow-up. Ann Oncol 22(suppl 6): vi64-vi68.

7. Tse V, Berman A (2012) Spinal Metastasis Follow-up. http:// login.medscape.com/login/sso/pa?urlCache=aHR0cDovL2VtZ WRpY2luZS5tZWRzY2FwZS5jb20vYXJ0aWNsZS8xMTU3OTg3L WZvbGxvd3Vw

8. Pawar A, Schlader E, Mac-Thiong JM, et al. (2010) Rare metastatic adenocarcinoma to the spine infiltrating three adjacent foramen in lumbar vertebrae. Orthopedics 33(12): pp. 928.

9. Rades D, Kuhnel G, Wildfang I, et al. (2001) Localised disease in carcinoma of unknown primary (CUP): The value of positive emission tomography (PET) for individual therapeutic management. Ann Oncol 12(1): 1605-1609.

10. Won Kim K, Krajewski K M, Jagannathan J P, et al. (2013) Cancer of Unknown Primary Sites: What Radiologists Need to Know and What Oncologists Want to Know. AJR 200(3):484-492.